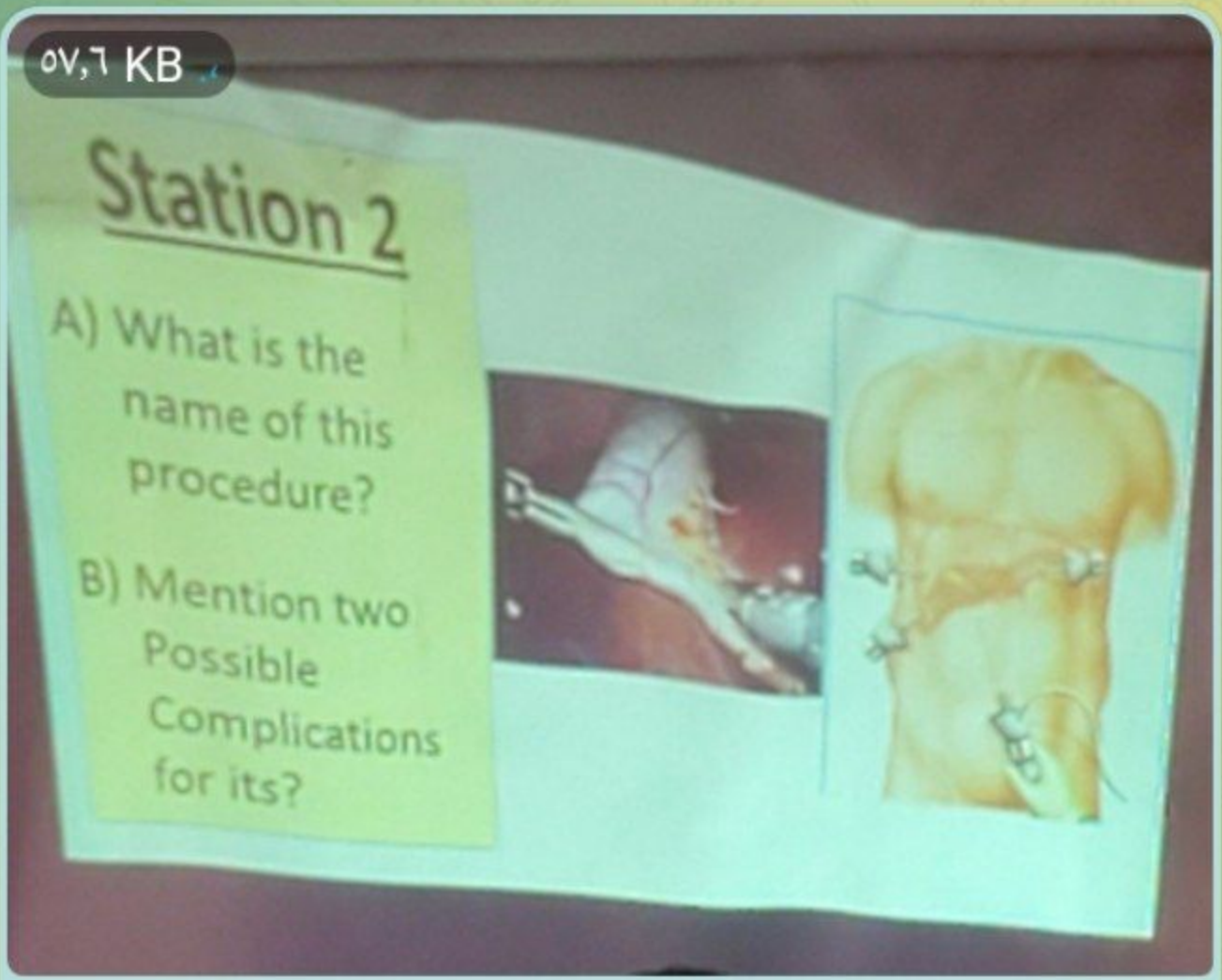

a(laproscopic cholecystectomy

b)leak of bile
bleeding
obstructive

ص 1:23

obstructive

ص 1:23

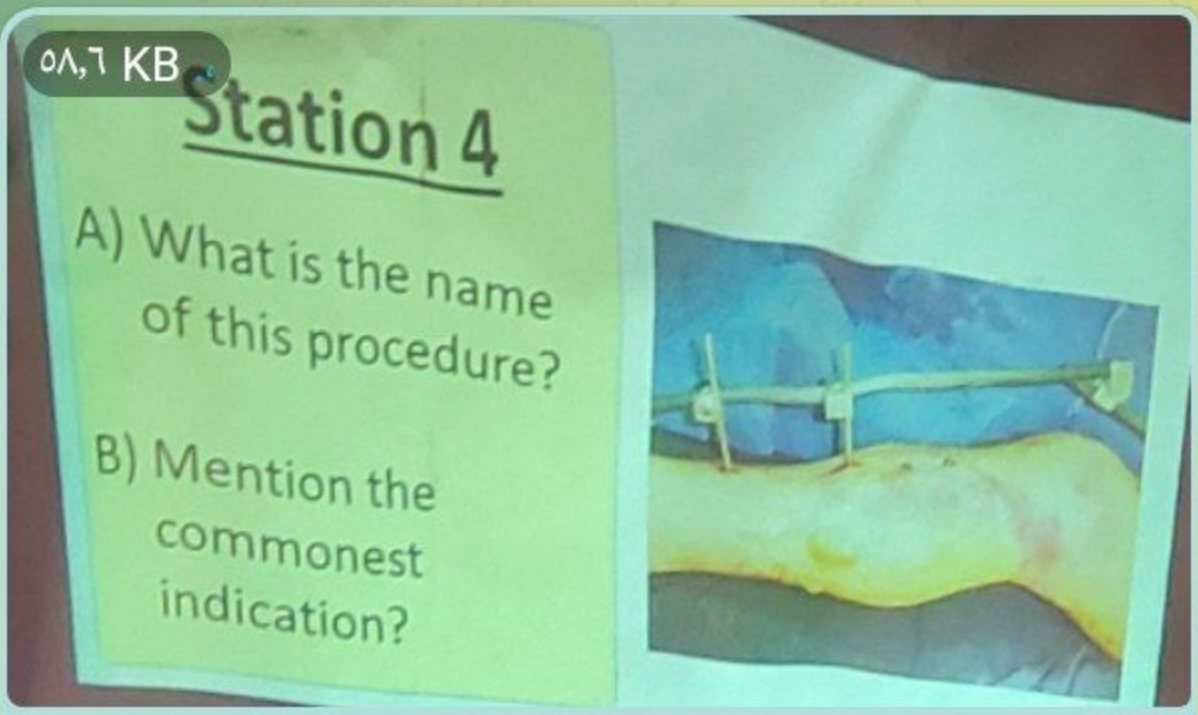

A)external fixator for compoud tibia fracture(hoffman, dynamic external fixator
b)copmound or open fracture or communitied

ص 1:24

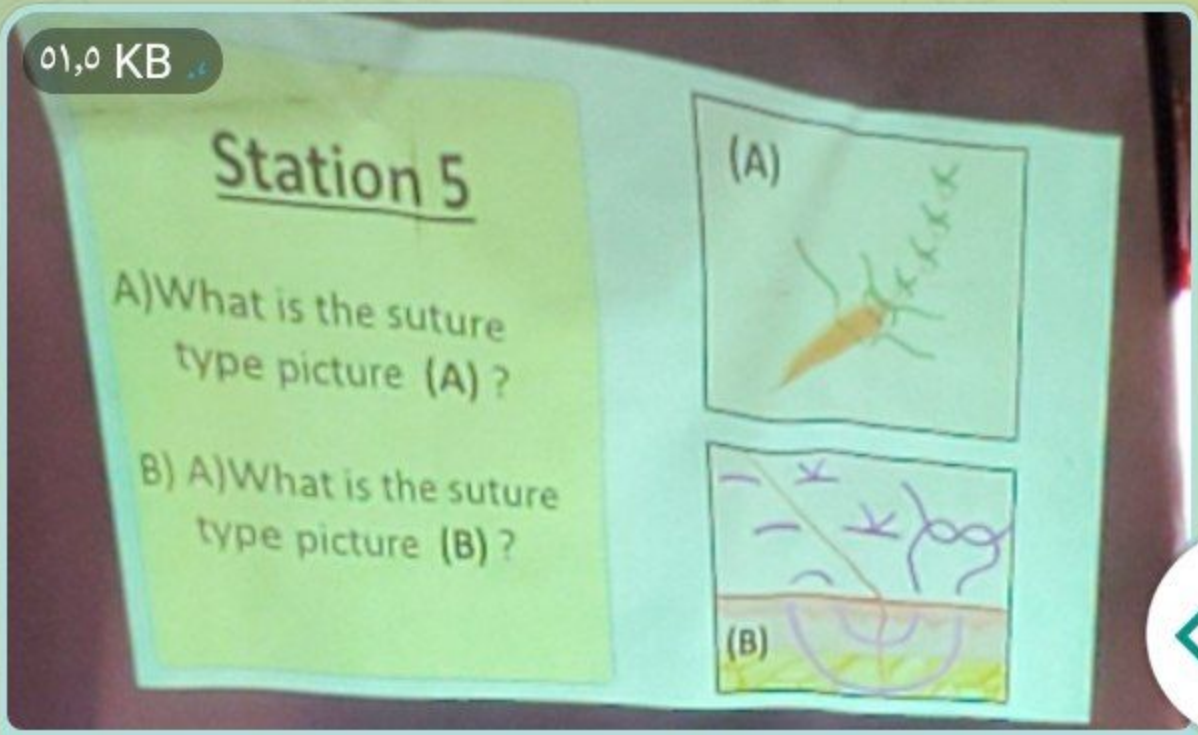

A)simple interrupted suture
b)vertical matress suture

ص 1:

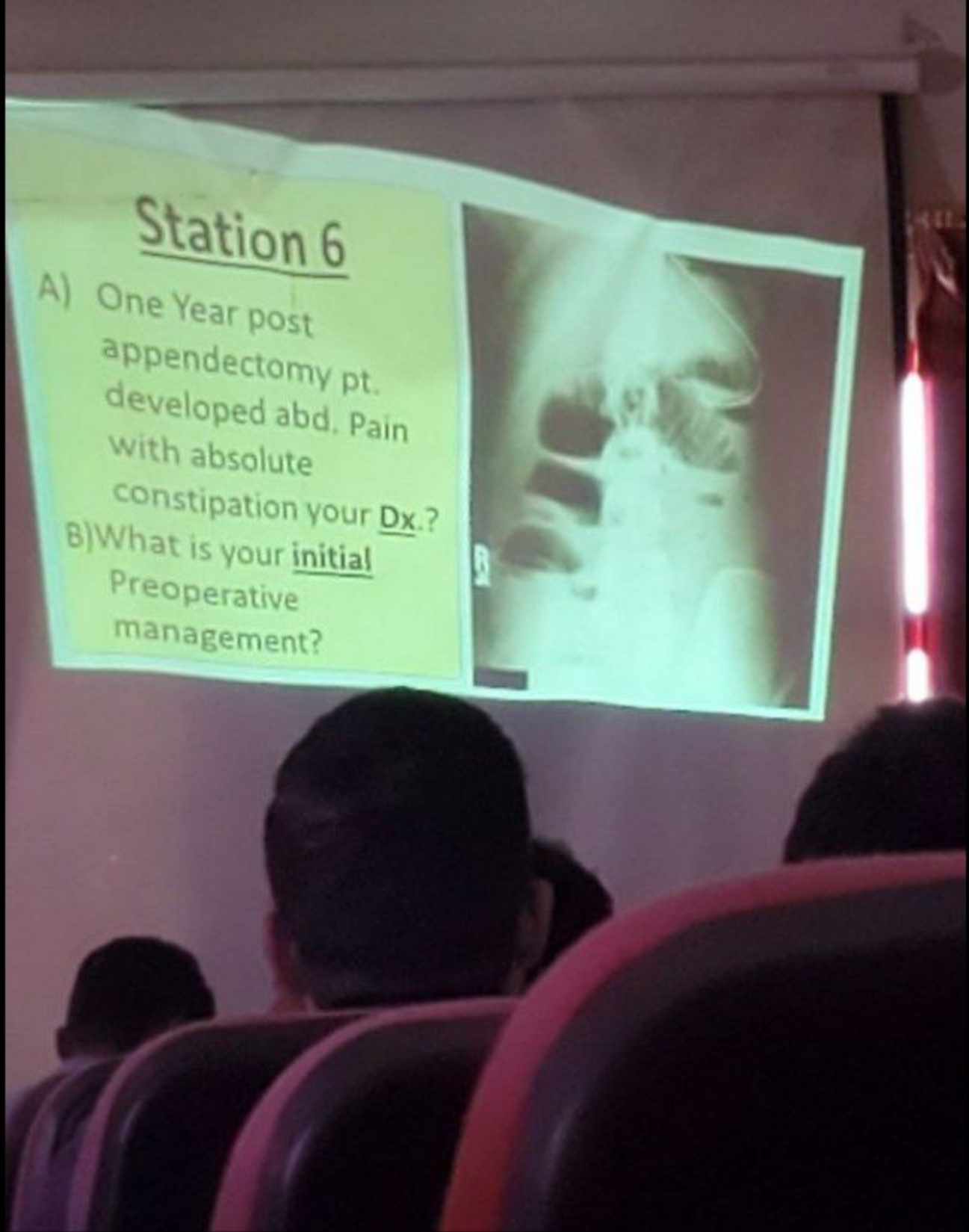
Station 6
A) One Year post appendectomy pt. developed abd. Pain with absolute constipation your Dx.?
B)What is your initial Preoperative management?

post appendectomy so A)adhesive intestinal obsturction
divertucilits

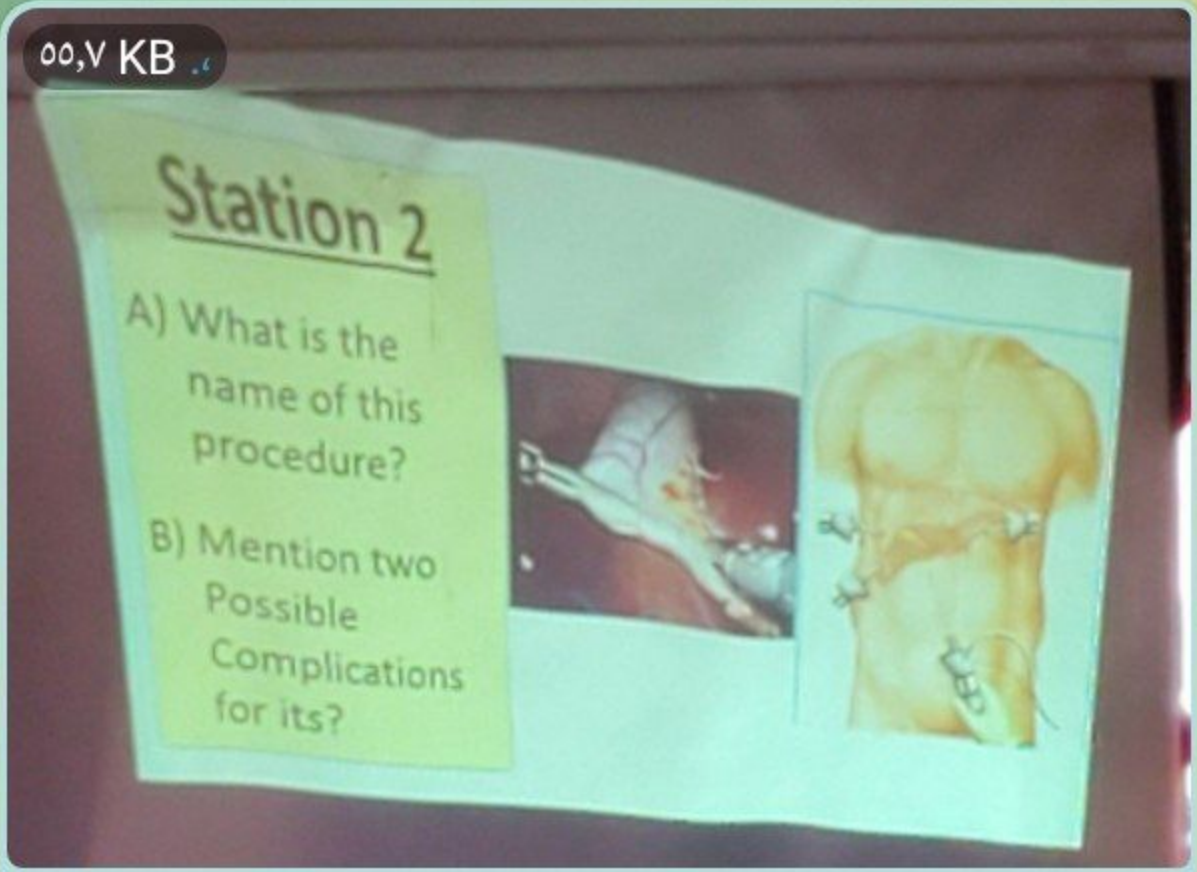

a)open laparoscopic cholecystoectmy
tallort triangle
b)leake bile
injury
bleeding
cholangitis

1:24 ص

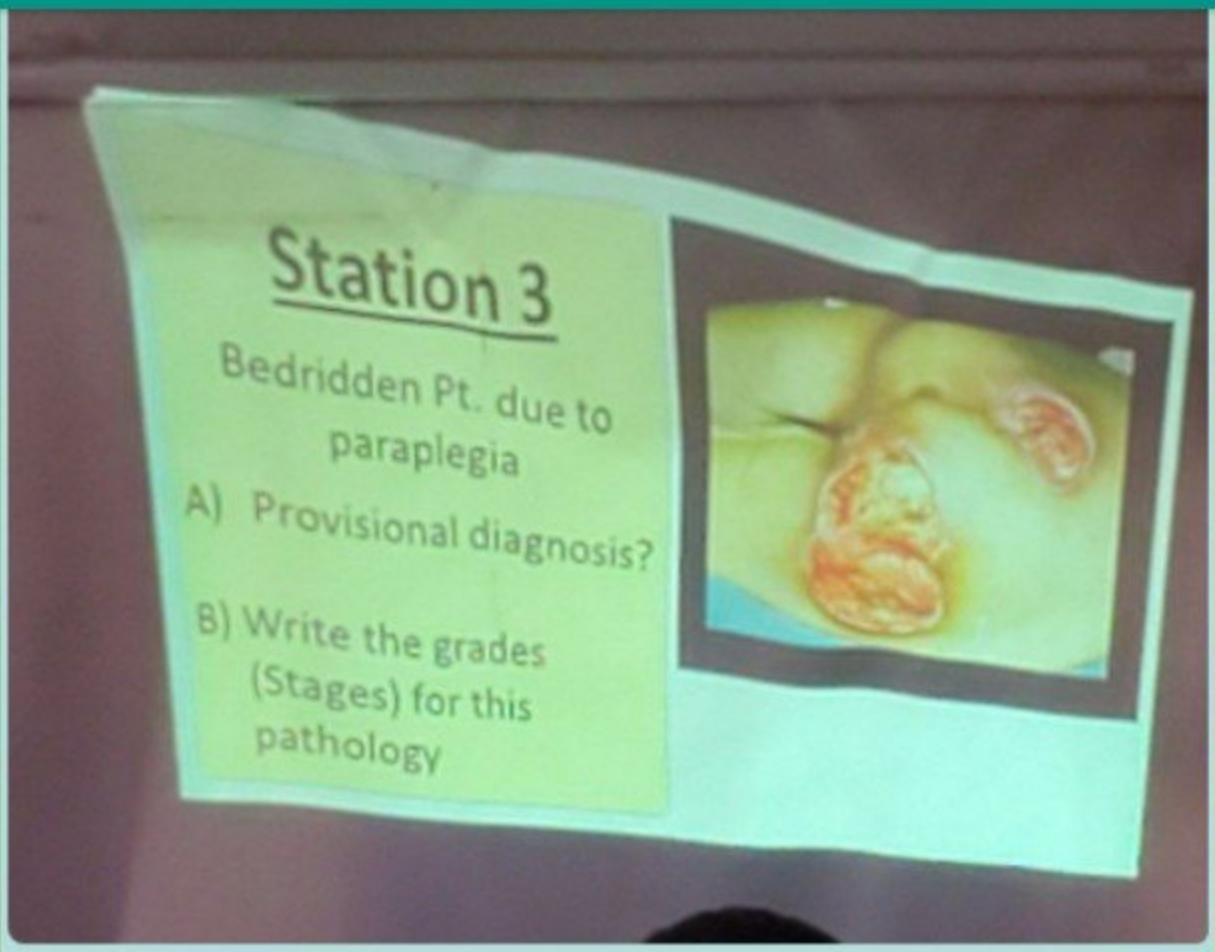

beds sore
stage 4

1:24 ص ✓✓

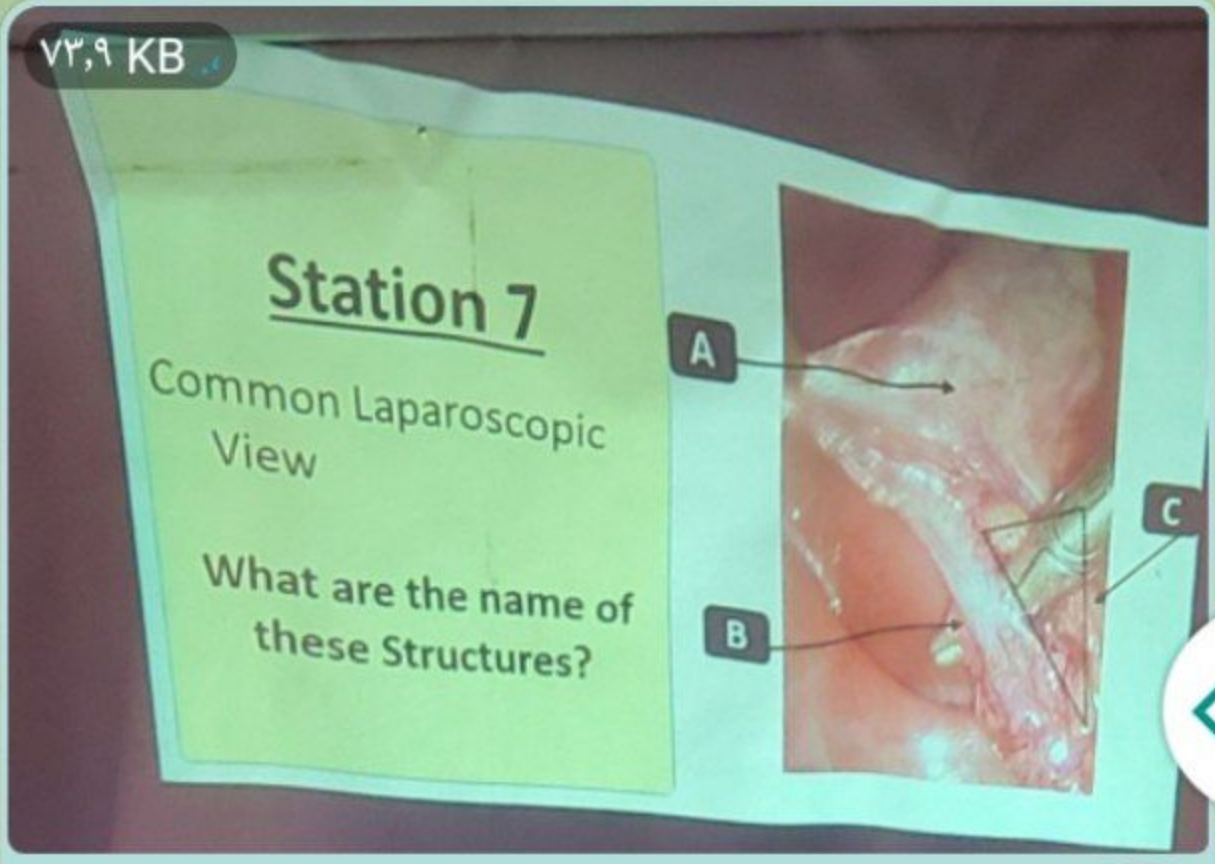

a... gallbladder
b...CBD

1:2٥ ص

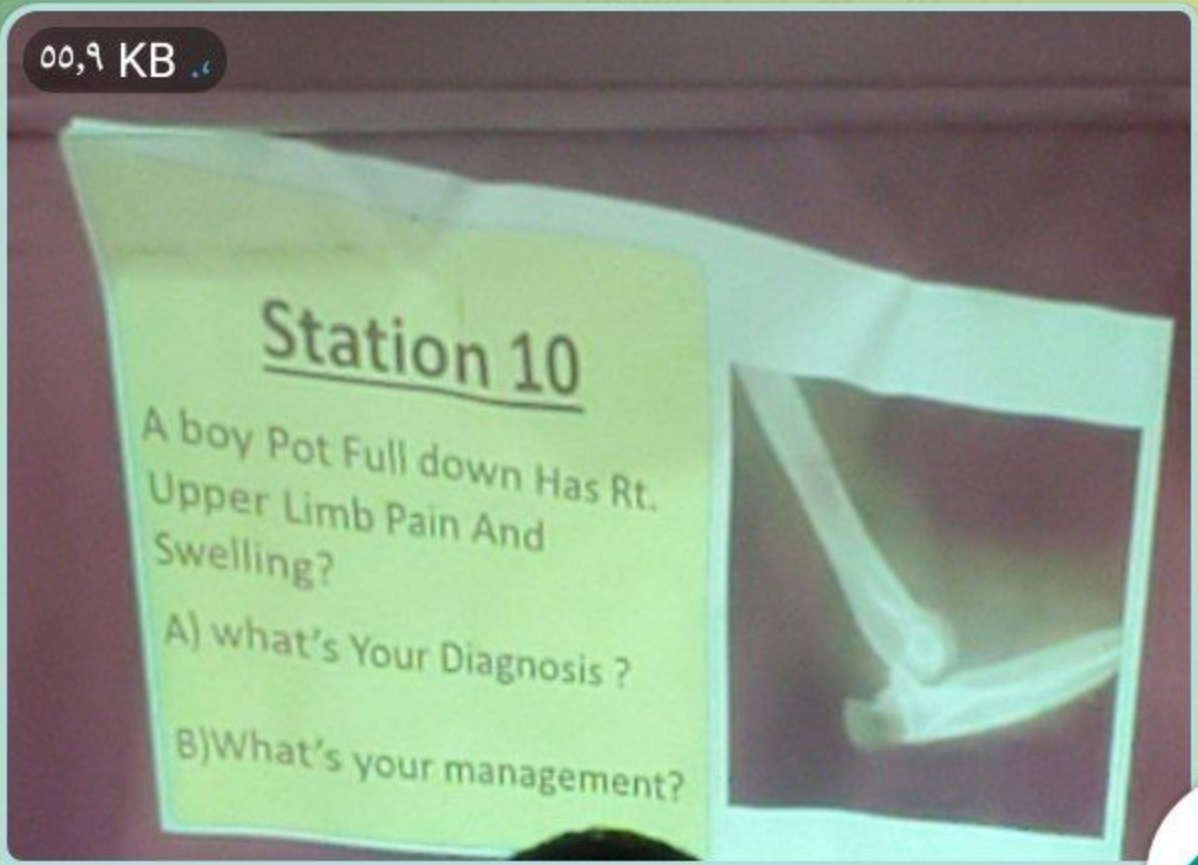

post dislocation.. rt elbow reduction

1:31 ص

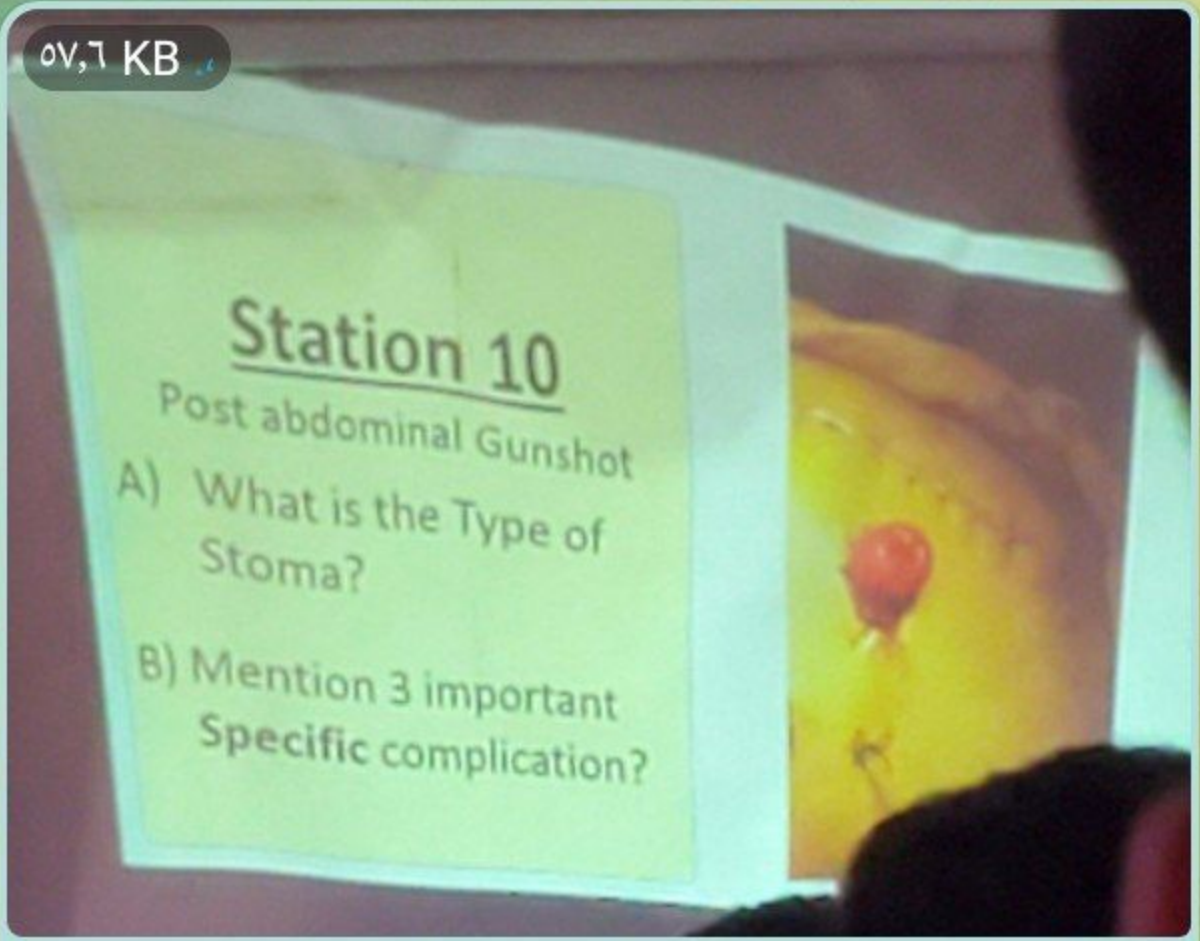

a. . end ileostomy.. rt side

b.... prolapse
parastomal hernia
retraction
irritiation

1:34 ص

initiation

ص 1:34

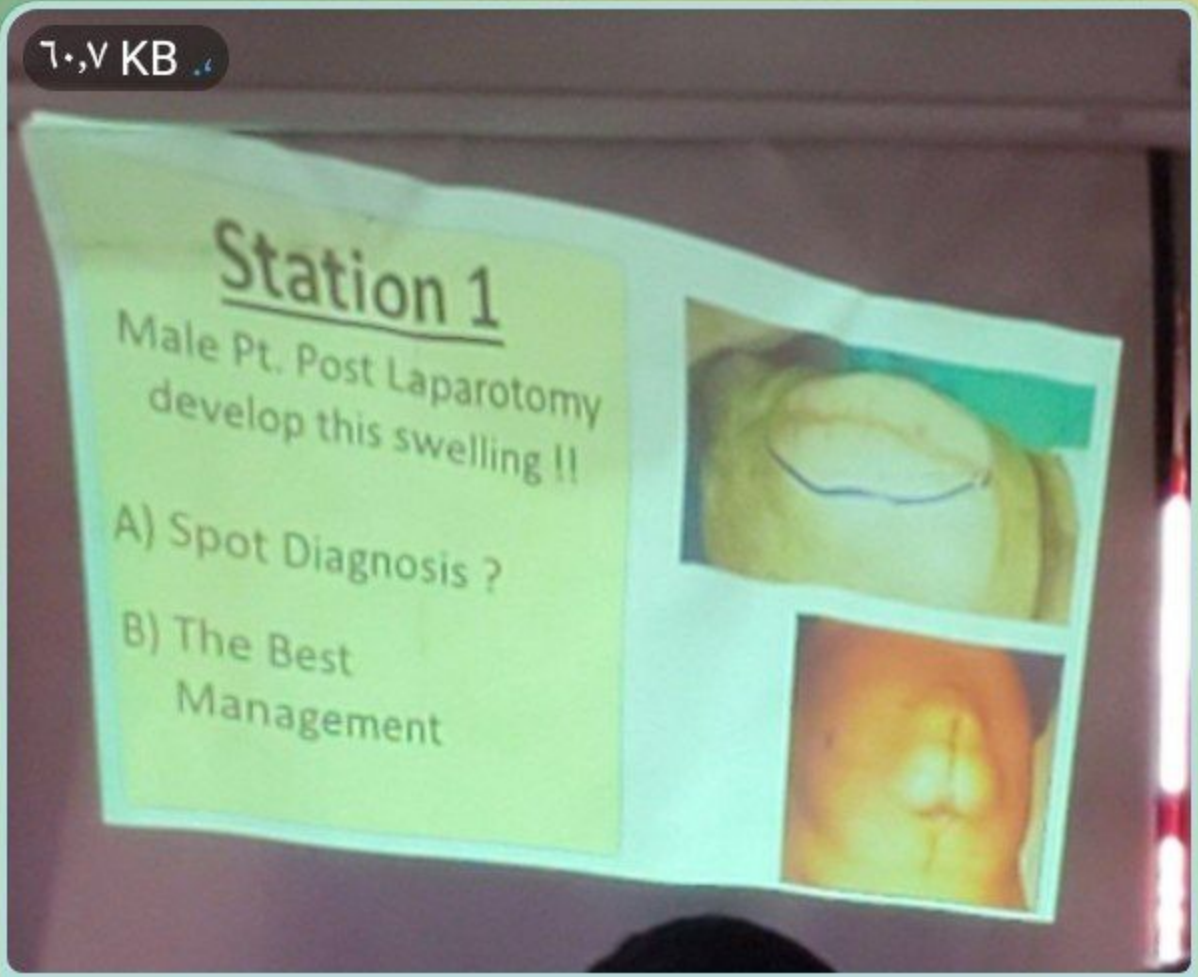

a.. incisional hernia

b.... hernioplasty
may's.. repair

ص 1:36

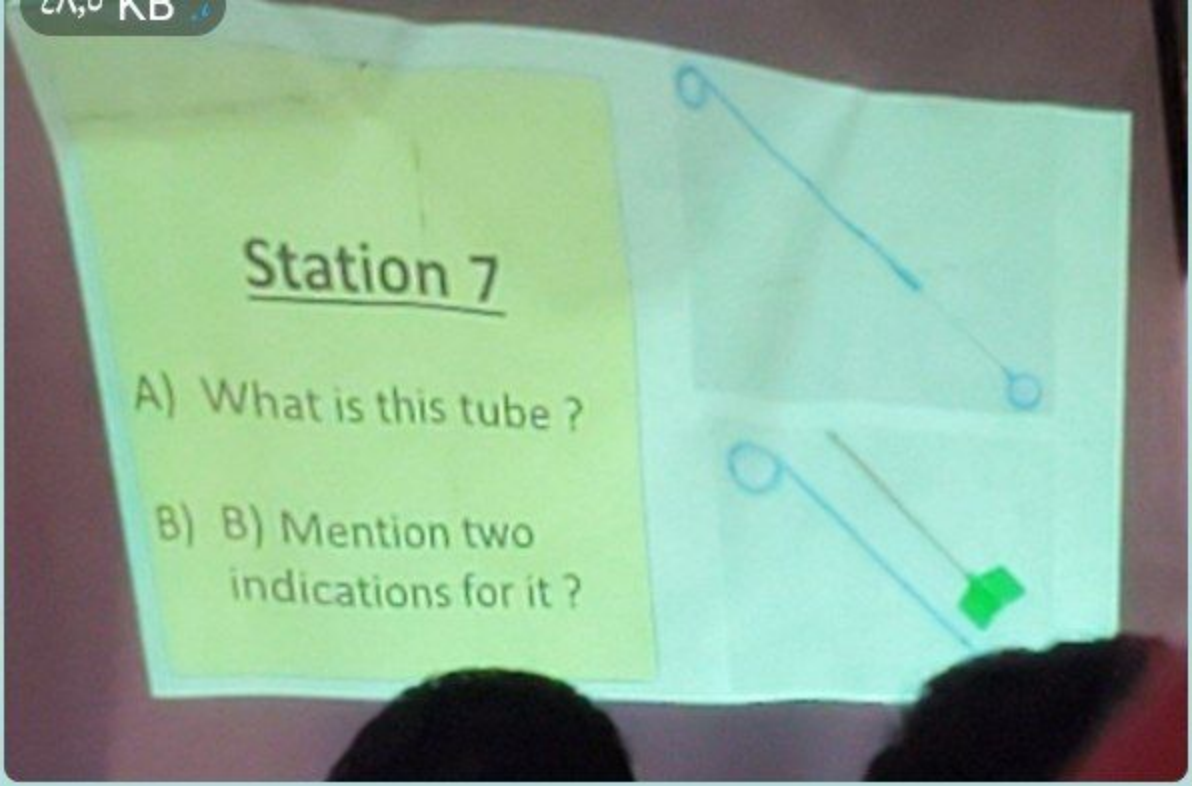

a. . . suprapubic ~~cystectomy~~ or cystestomy

b.... urethral inj
stricture
tumor

معدلة 1:55 ص

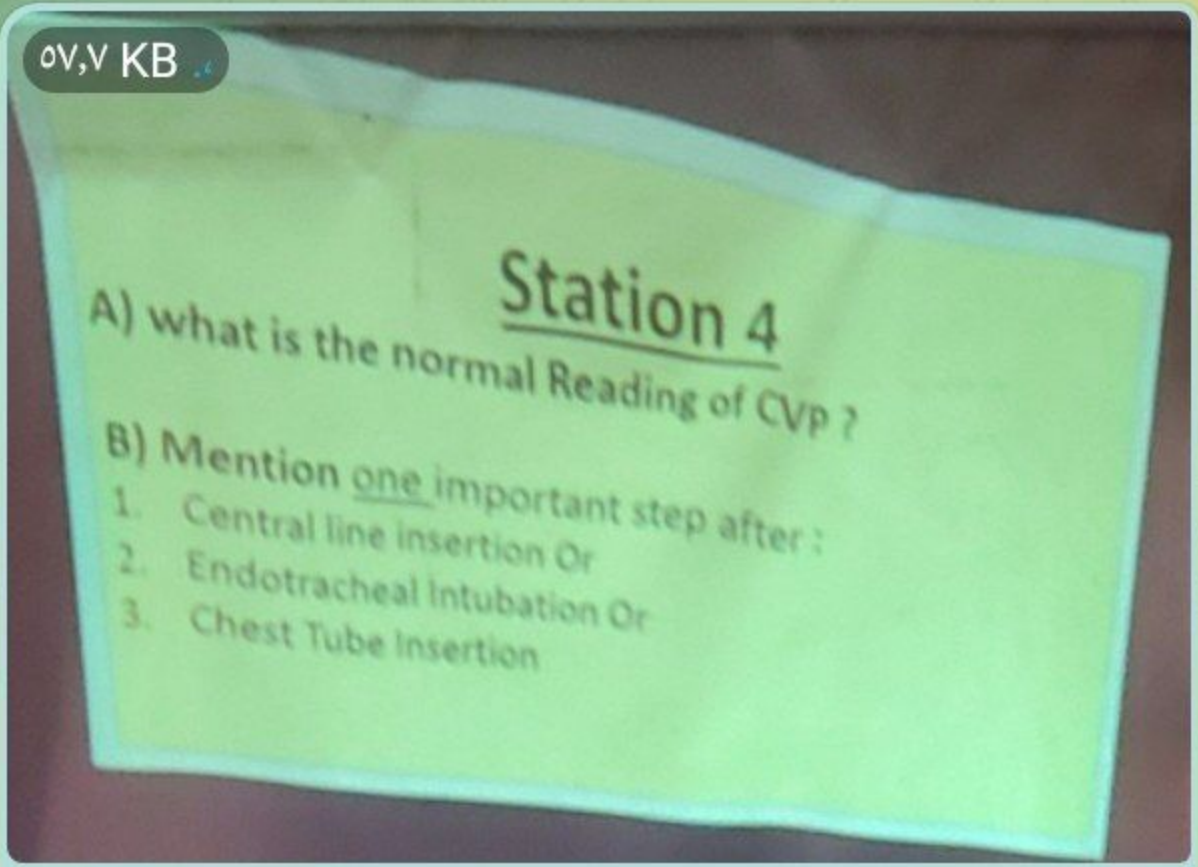
٥٧,٧ KB
Station 4
A) what is the normal Reading of CVP ?
B) Mention one important step after :
1. Central line insertion Or
2. Endotracheal Intubation Or
3. Chest Tube Insertion

a.. 8-12 cm water
b.... chest x ray

1:40 ص

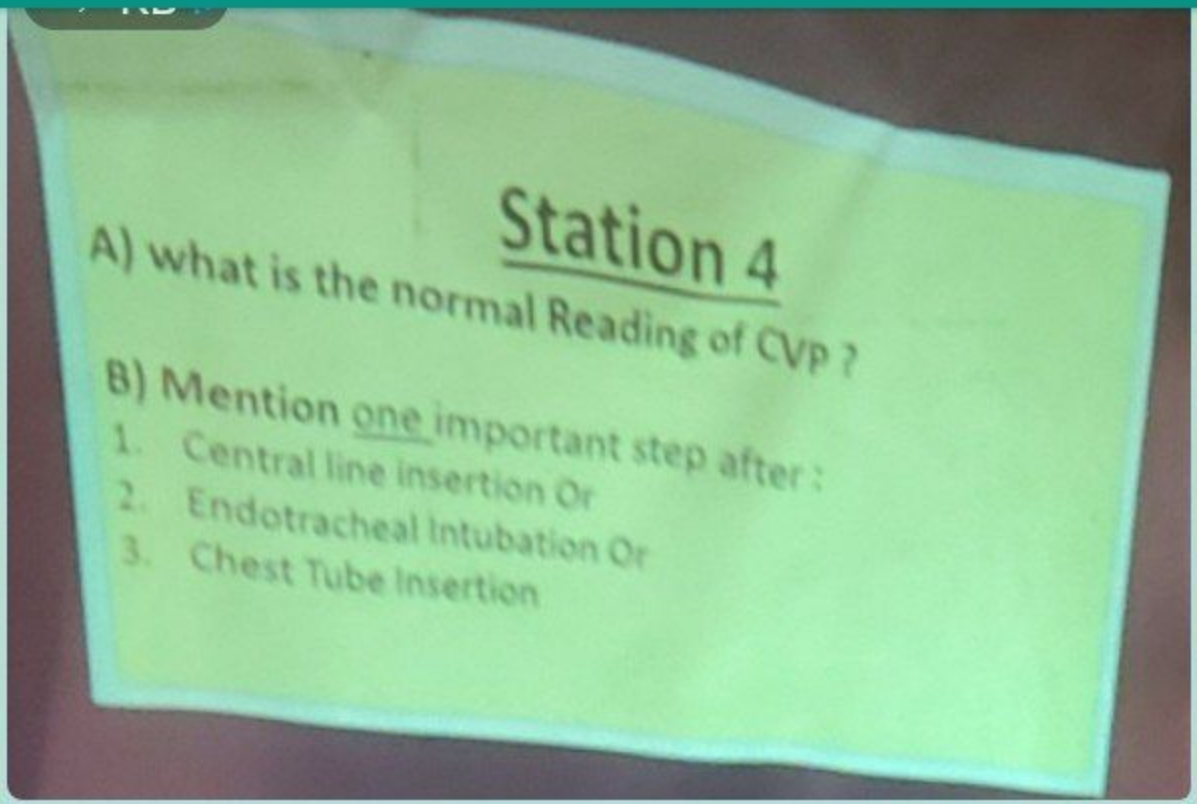
Station 4
A) what is the normal Reading of CVP ?
B) Mention one important step after :
1. Central line insertion Or
2. Endotracheal Intubation Or
3. Chest Tube Insertion

a.. 8-12 cm water
b.... chest x ray

1:40 ص

b.... chest x ray

1:40 ص

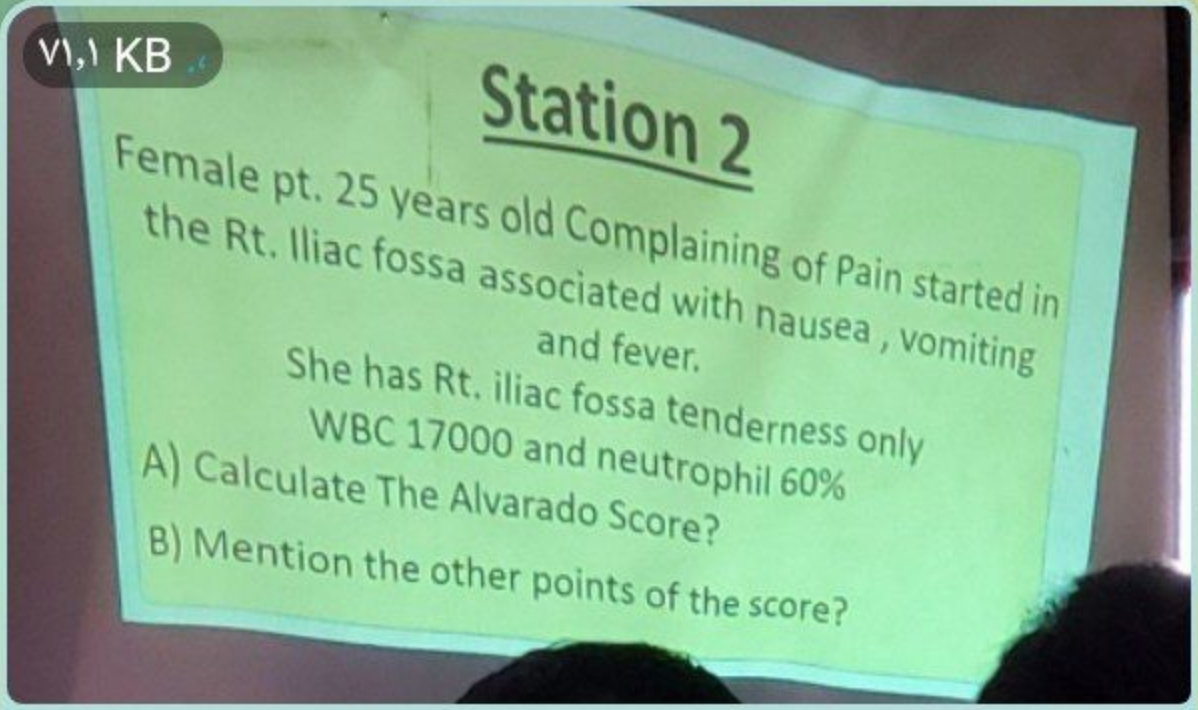
٧١,١ KB
Station 2
Female pt. 25 years old Complaining of Pain started in the Rt. Iliac fossa associated with nausea , vomiting and fever.
She has Rt. iliac fossa tenderness only
WBC 17000 and neutrophil 60%
A) Calculate The Alvarado Score?
B) Mention the other points of the score?

only 2... lecucytosis
tender rt iliac
score.. 6
b👇

1:43 ص

Alvarado score	
Symptoms	
Abdominal pain that migrates to the right iliac fossa	1
Anorexia (loss of appetite) or ketones in the urine	1
Nausea or vomiting	1
Tenderness in the right iliac fossa	2
Signs	
Rebound tenderness (Blumberg)	1
Fever of 37.3 °C or more	1
Laboratory	
Leukocytosis > 10,000	2
Neutrophilia > 70%	1
TOTAL	**10**

b 👇

1:43 ص

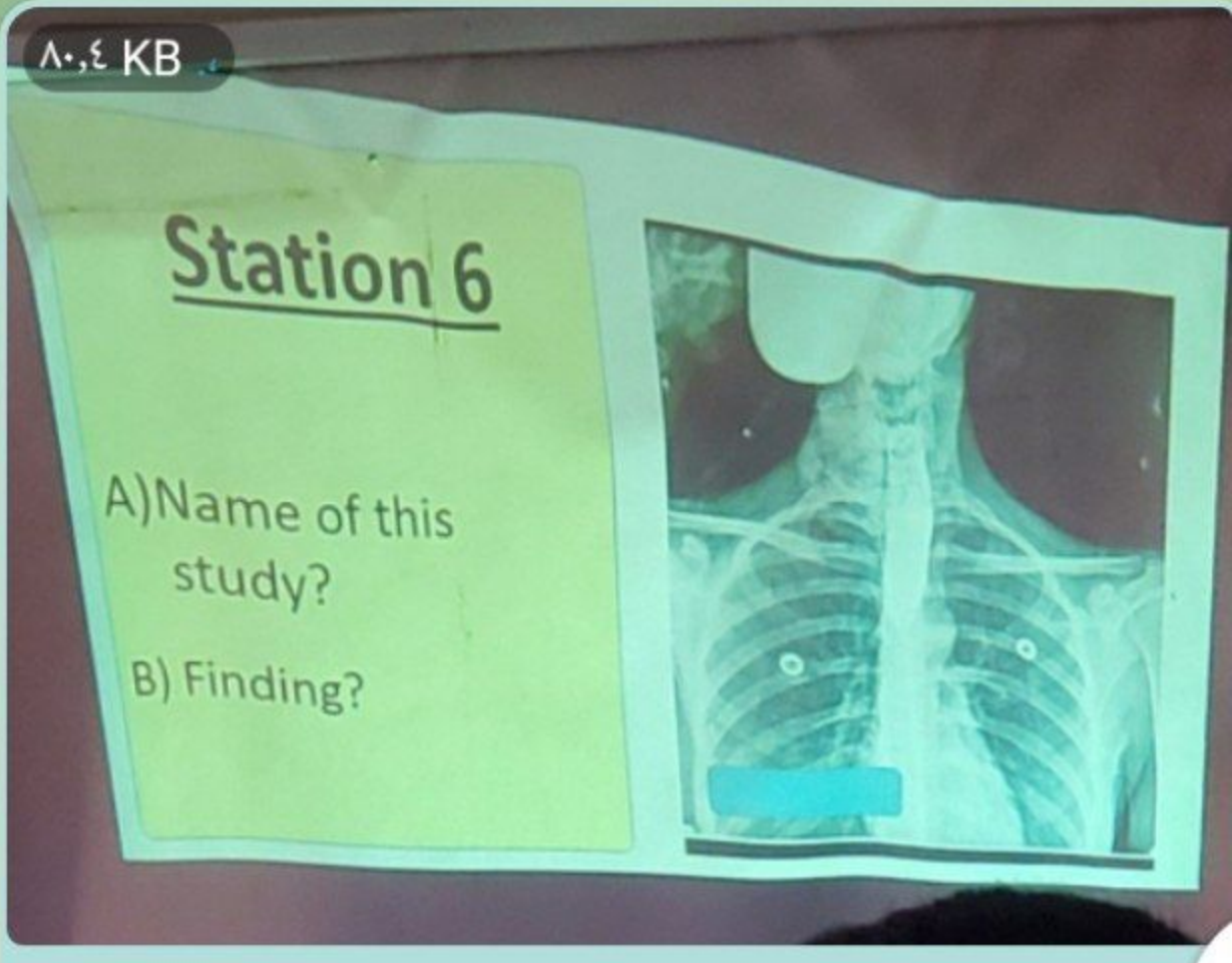

barium swallow..

stricture in middle part of esophageu

1: ص

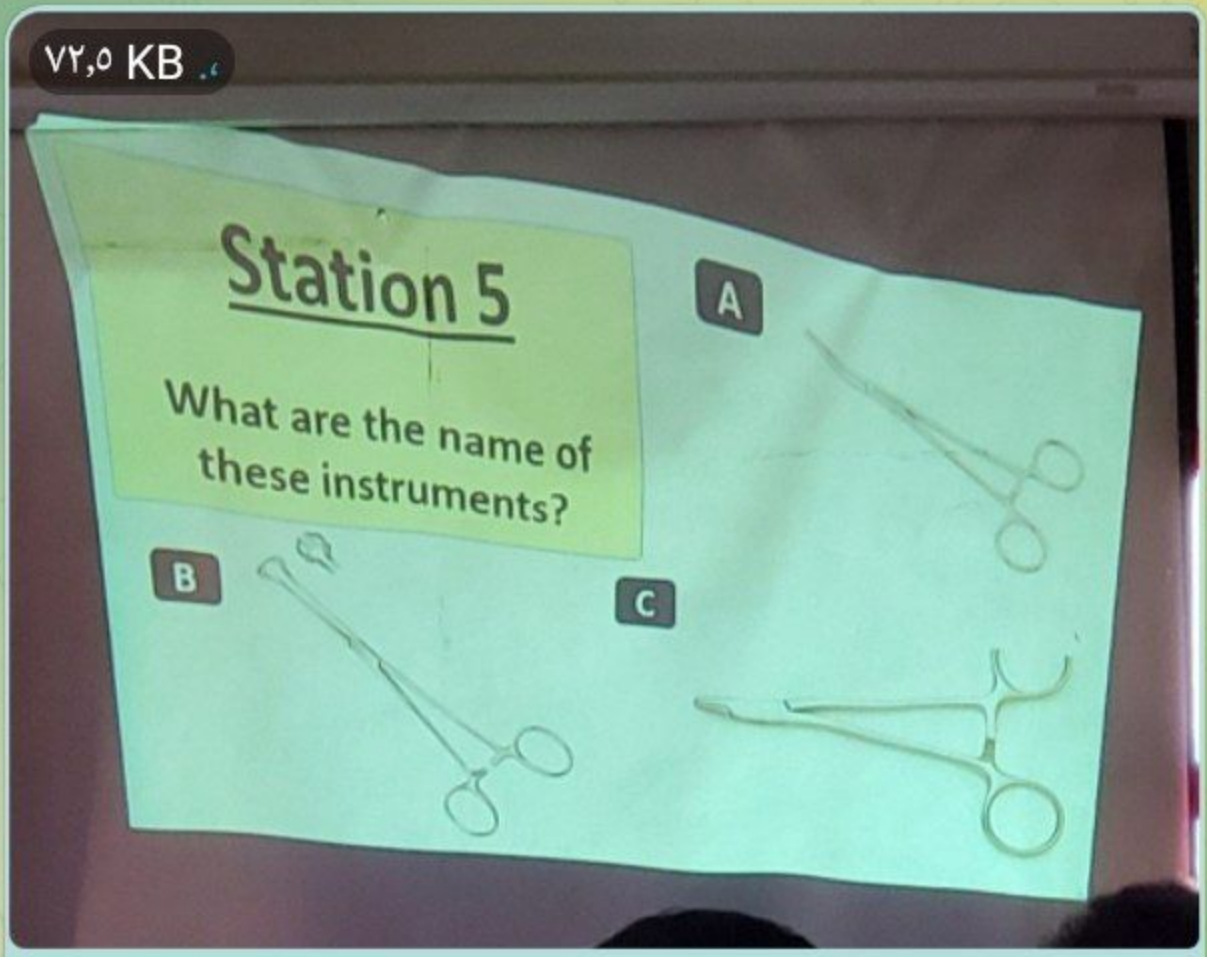

a... artery forcep.. curved
b... babcock
c.. needle holder

1:50 ص

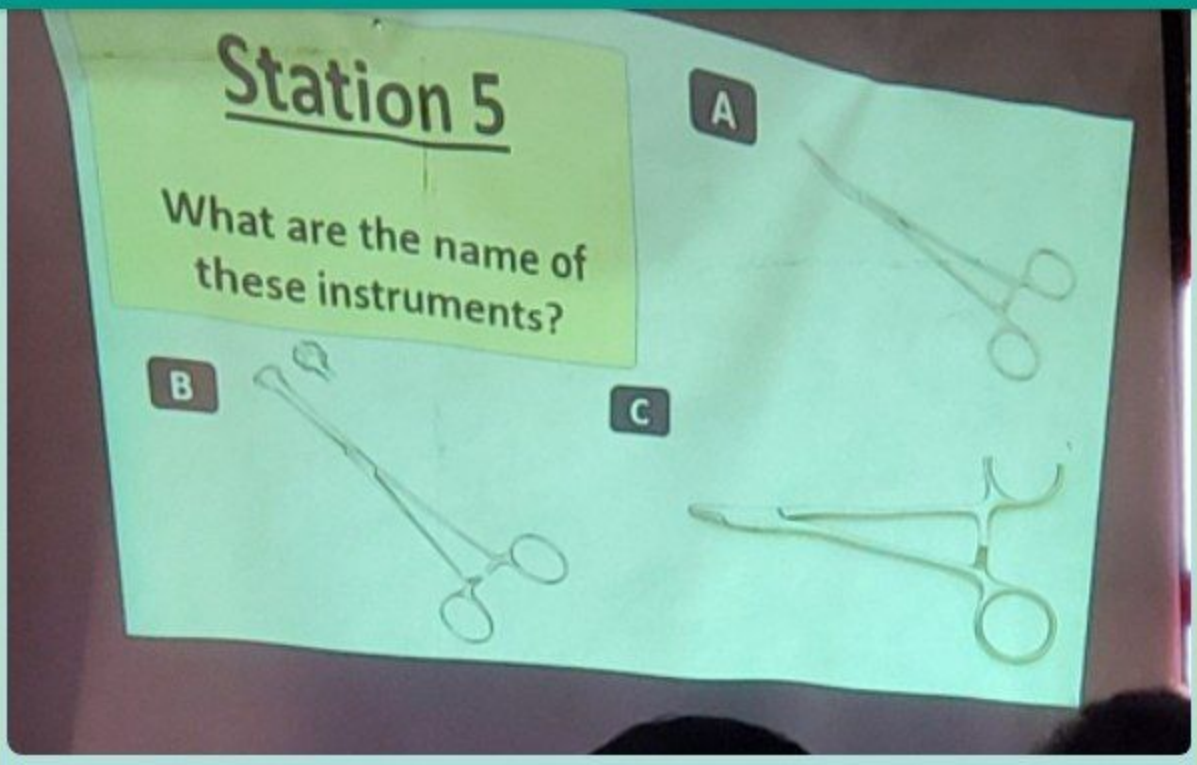

a... artery forcep.. curved
b... babcock
c.. needle holder

1:50 ص ✓✓

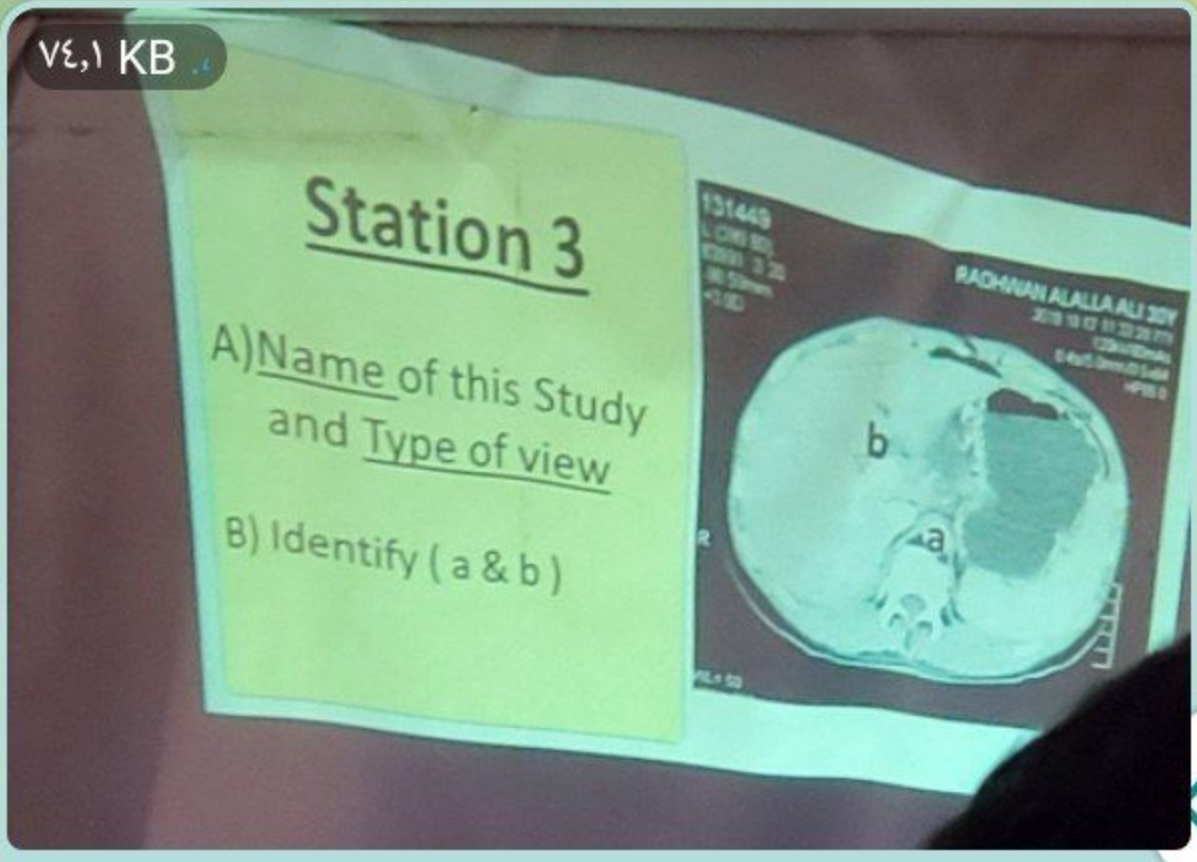

a.. CT.. axial with contrast abdomen ...
b..a. . dilated aorta
b.... portal vein... .

1:53 ص ✓✓